

Gangrenous Cecal Volvulus; A Case Report and Review of Literature

Gangrenöz Çekum Volvolusu Bir Olgu Sunumu ve Literatürün Derlenmes

Gangrenous Cecal Volvulus

Selim Sözen, Süleyman Çetinkünar, Hasan Erdem, Koray Daş, Ebru Menekşe Adana Numune Eğitim ve Araştırma Hastanesi Genel Cerrahi Kliniği, Adana, Türkiye

18. Ulusal Cerrahi Kongresinde (23-27 Mayıs 2012 İzmir Kaya Otel) Pb-99 Numarası ile Poster Sunu Olarak Kabul Edilmiş ve Sunulmuştur.

Özet

Çekal volvulus akut intestinal obstrüksiyonun nadir bir sebebi olarak, çekum ve terminal ileumun kendi mezenterleri etrafında ve aksial planda bükülmesidir. Çekal volvulus derhal laparotomi gerektiren acil cerrahi bir durumdur. Hastanın genel durumuna bağlı olmak kaydı ile rezeksiyon ve anastomoz önerilen tedavi seçeneğidir. Bu yazıda, karın ağrısı ve distansiyon şikayeti ile başvuran gangrenöz çekum volvolusu tanısı konan ileri düzeyde mental retarde 45 yaşında bayan hasta sunulmuştur.

Anahtar Kelimeler

Volvulus; Çekum; İntestinal Obstrüksiyon; Karın Ağrısı

Abstract

Cecal volvulus as an uncommon cause of acute intestinal obstruction is to axial twist of the cecum and terminal ileum around their mesentery. Cecal volvulus is a surgical emergency requiring urgent laparotomy. Resection and anastomosis is the proposed choice of the operation depending on the general condition of the patient. In this paper, we report a case of gangrenous cecal volvulus seen in a severely mentally retarded 45-year-old woman who presented with abdominal pain and distension.

J Clin Anal Med 2016;7(1): 114-6

Keywords

Volvulus; Cecum; Intestinal Obstruction; Abdominal Pain

 DOI: 10.4328/JCAM.1285
 Received: 10.09.2012
 Accepted: 14.10.2012
 Printed: 01.01.2016

 Corresponding Author: Selim Sözen, Yurt Mahallesi 71335
 Sokak 13/19
 İrfan Altaş Apt. Çukurova, Adana, Türkiye.

 E-Mail: selimsozen63@yahoo.com
 E-Mail: selimsozen63@yahoo.com

114 | Journal of Clinical and Analytical Medicine

Introduction

Cecal volvulus is a life-threatening surgical emergency caused by malrotation of the cecum, which results in partial or complete bowel obstruction and subsequent vascular impairment to the bowel. It is a rare cause of intestinal obstruction [1,2]. In this paper, we report a case of gangrenous cecal volvulus seen in a severely mentally retarded 45-year-old woman who presented with abdominal pain and distension. She had no surgical history. she was successfully treated with right colectomy and primary anastomosis.

Case Report

A 45-year-old woman was admitted with acute abdominal pain,distension and constipation. The patient had a temperature of 38.2°C, blood pressure of 110/70 mm Hg, and a heart rate of 92 beats per minute. On physical examination, her abdomen was diffusely distended with rebound tenderness. The abdomen was appreciated in the hypogastrium upon palpation. Laboratory studies demonstrated leukocytosis (12700 per cubic mm), hypokalemia, and prerenal azotemia. Abdominal radiographs were obtained and showed massively distended large bowel, and was suggestive of obstruction due to volvulus (Figure 1). A contrast-enhanced computed tomography (CT) scan of the abdomen showed grossly dilated cecum and ascending colon measuring approx-15 cms in maximum calibre occupying central position in the abdomen(Figure 2).

An emergent laparotomy disclosed the axial twisting of the cecum, involving the terminal ileum and the ascending colon. Early signs of strangulation necrosis were noted at the volvulus and surrounding area(Figure 3). A right hemicolectomy and distal ileal resection were performed, followed by an ileocolic anastomosis. The patient made an uneventful recovery and was discharged home on the day 6.

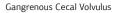

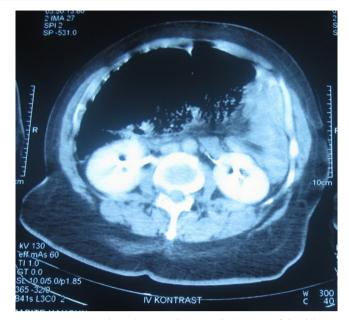

Figure 2. A contrast-enhanced computed tomography (CT) scan of the abdomen showed grossly dilated cecum and ascending colon measuring approx-15 cms in maximum calibre occupying central position in the abdomen.

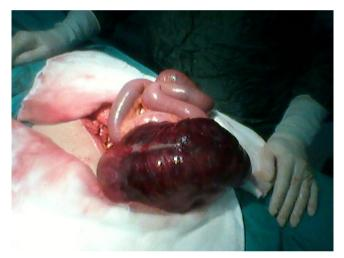

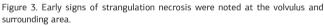

Discussion

Cecal volvulus is a rare condition, and its incidence is reported to range from 2.8 to 7.1 per million people per year[2]. The majority of patients with caecal volvulus present a complete axial rotation that produces twisting of the mesentery and its vessels, affecting caecal vascularisation[3]. Cecal volvulus is the result of abnormal mobility of the cecum caused by developmental improper fusion of cecal mesentery with the posterior parietal peritoneum[1]. In the young age group, the volvulus was caused by postsurgical adherences, congenital malformations, Hirshsprung's disease, or pregnancy[4].

Cecal volvulus usually develops in younger patients and more often in women[5]. In contrast, volvulus in the aged patients was associated with chronic constipation, distal colon obstruction, or senile dementia[6]. The clinical symptoms of caecal volvulus are similar to those of blockage of the small intestine. Patients exhibit symptoms consistent with bowel obstruction, including abdominal pain, distension, constipation, obstipation, nausea, and vomiting[7]. In cecal volvulus, the radiological findings that can be detected on plain radiographs are cecal dilatation, airfluid levels, small bowel dilatation, absence of gas in distal colon,

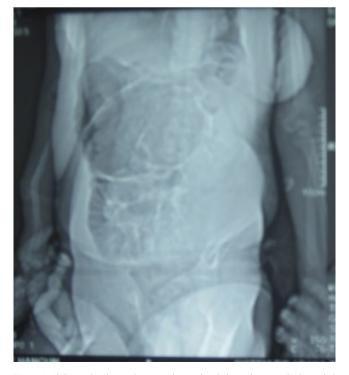

Figure 1. Abdominal radiographs were obtained and showed massively distended large bowel, and was suggestive of obstruction due to volvulus.

and dilated small bowel loops localized lateral to a dilated cecum[2]. Abdominal x-rays may be diagnostic, however if further imaging is felt necessary then computed tomography (CT) or watersoluble contrast enema should be diagnostic. The "coffee bean", "bird beak", and "whirl" signs are three of the common CT findings associated with acute cecal volvulus. The CT scan finding of a whirl sign is highly suggestive of volvulus. This sign is caused by soft tissue density bowel loops whirling around a point of torsion with low-attenuating mesentery and enhancing blood vessels radiating from the bowel[8].

Surgical treatment of cecal volvulus consists of untwisting the bowel, decompressing the distended segments, removing the devitalized tissue and preventing recurrence. When the cecum is viable then cecostomy, cecopexy or resection is acceptable depending on the condition of the patient. The preferred treatment for a gangrenous colon is resection, usually a right hemicolectomy. The decision to perform a primary anastomosis or ileostomy depends on the patient's condition and the situation of the colon at the time of surgery[6,7,9].

Cecal volvulus is an infrequently encountered clinical condition and an uncommon cause of intestinal obstruction. Therapeutic alternatives depends on the patient's history, the clinical symptoms, the surgical findings, and the surgeon training in the different techniques. Surgery remains the accepted approach in managing cecal volvulus, but selection of the best surgical procedure to use remains controversial. The preferred treatment for a gangrenous colon is resection, usually a right hemicolectomy.

Competing interests

The authors declare that they have no competing interests.

References

1. Berger JA, van Leersum M, Plaisier PW. Cecal volvulus: case report and overview of the literature. Eur J Radiol Extra 2005; 55:101–103.

2. Consorti ET, Liu TH. Diagnosis and treatment of caecal volvulus. Postgrad Med J 2005; 81:772–776.

3. Cózar Ibáñez A, Medina Cuadros M, del Olmo Escribano M. Cecal volvulus in Cornelia de Lange syndrome Rev Esp Enferm Dig. 2004;96:85–6.

4. Ruiz-Tovar J, Calero García P, Morales Castiñeiras V, Martínez Molina E.. Caecal volvulus: presentation of 18 cases and review of literature Cir Esp. 2009 Feb;85(2):110-3. Epub 2009 Feb 5.

5. Pirro N, Corroller LE, Solari C, Merad A, Sielezneff I, Sastre B. Cecal volvulus. Anatomical bases and physiopathology. Morphologie. 2006;90:197–202.

Katoh T, Shigemori T, Fukaya R, Suzuki H Cecal volvulus: report of a case and review of Japanese literature. World J Gastroenterol. 2009 May 28;15(20):2547-9.
 Madiba TE, Thomson SR. The management of cecal volvulus. Dis Colon Rectum. 2002;45(2):264-267.

8. Moore CJ, Corl FM, Fishman EK. CT of cecal volvulus: unravelinf the image. AJR 2001;177:95–8.

9. Lau KC, Miller BJ, Schache DJ, Cohen JR: A study of large-bowel volvulus in urban Australia. Can J Surg 2006, 49:203-7.

How to cite this article:

Sözen S, Çetinkünar S, Erdem H, Daş K, Menekşe E. Gangrenous Cecal Volvulus; A Case Report and Review of Literature. J Clin Anal Med 2016;7(1): 114-6.